Tab. II.

Hofmeister. Tabulae gynaecologicae.

Viscera genitalia mulieris
desuper visa.



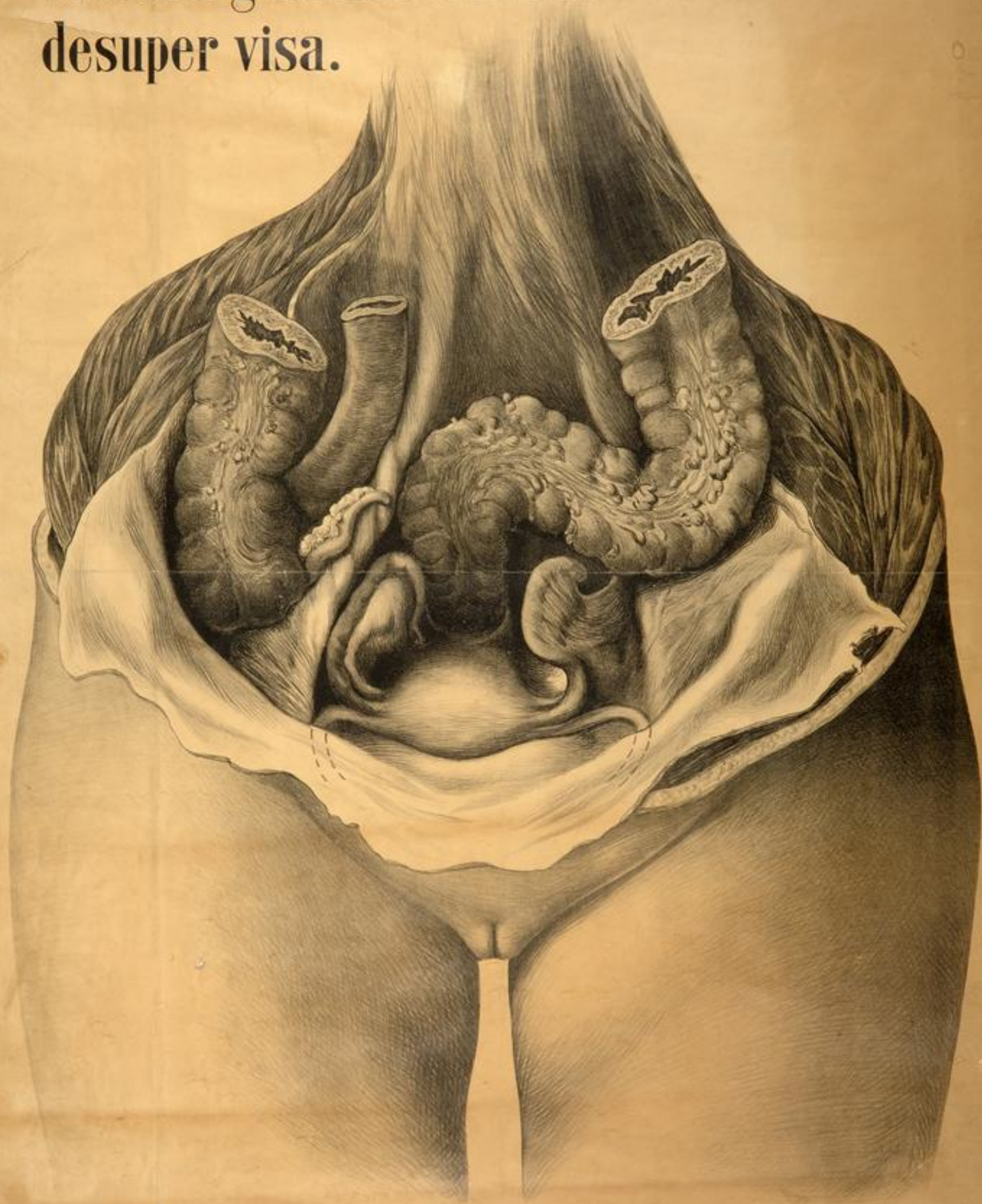

Tab. IV. Glandulae lymphaticae genital. mulieris.

Holmeier, Tabulae gynaecologicae



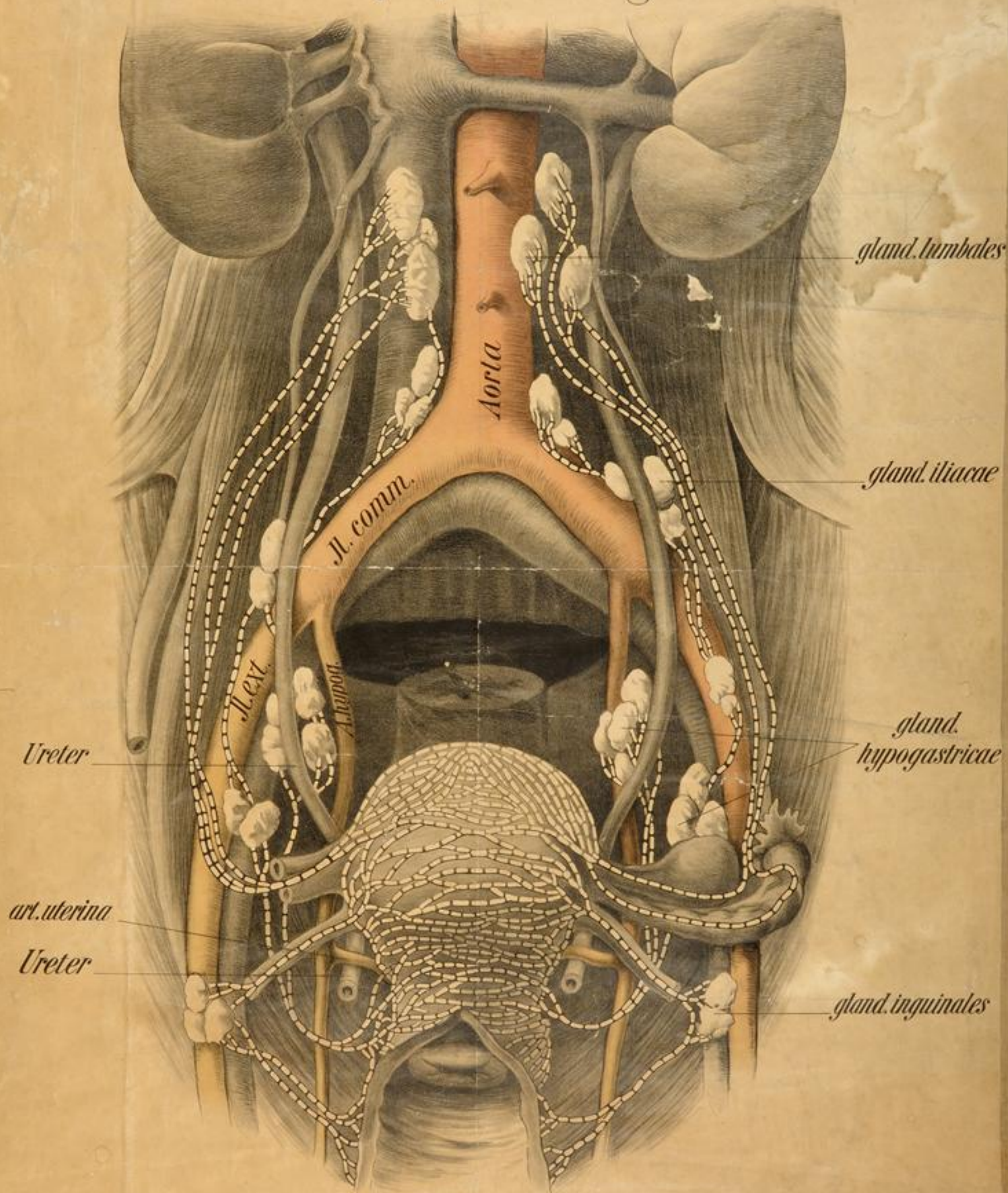

Tab. V.

Holmeier, Tabulae gynaecologicae

Exploratio
bimanualis.



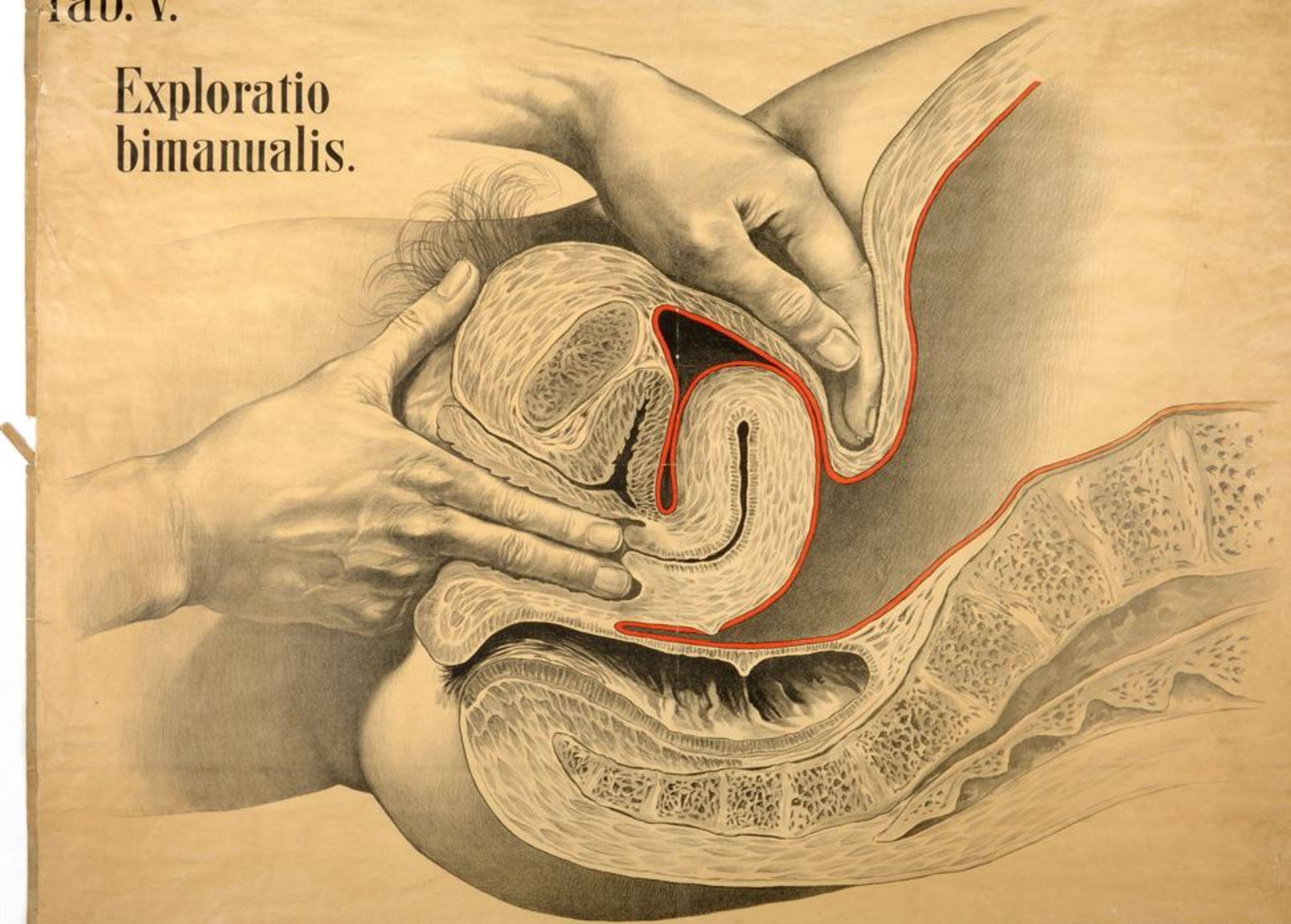

Verlag von J. F. Bergmann, Wiesbaden

Retroflexio uteri.

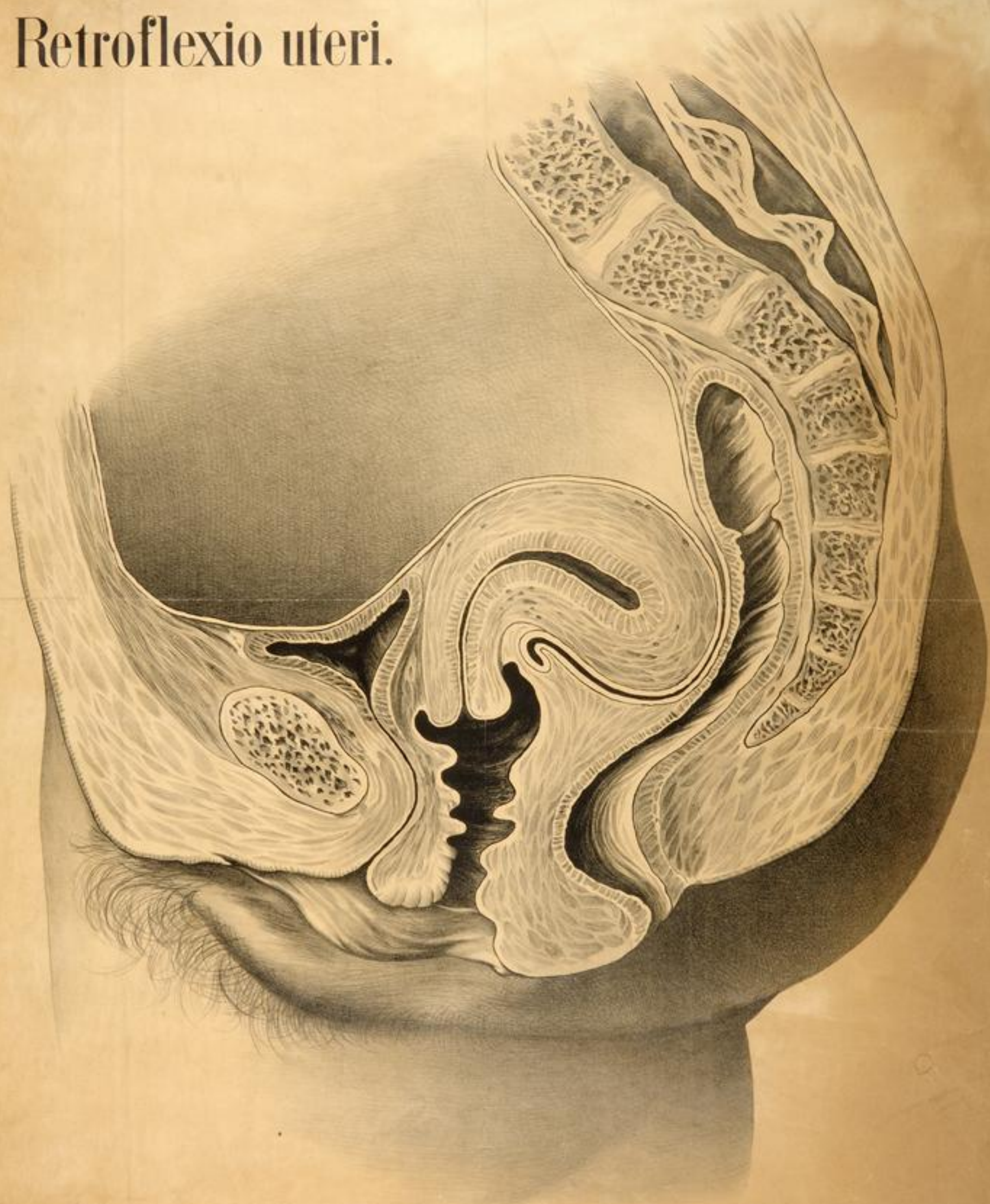

Tab. IX. Pessarium Hodge recte applicatum.

Hofmeister. Tabulae gynaecologicae.



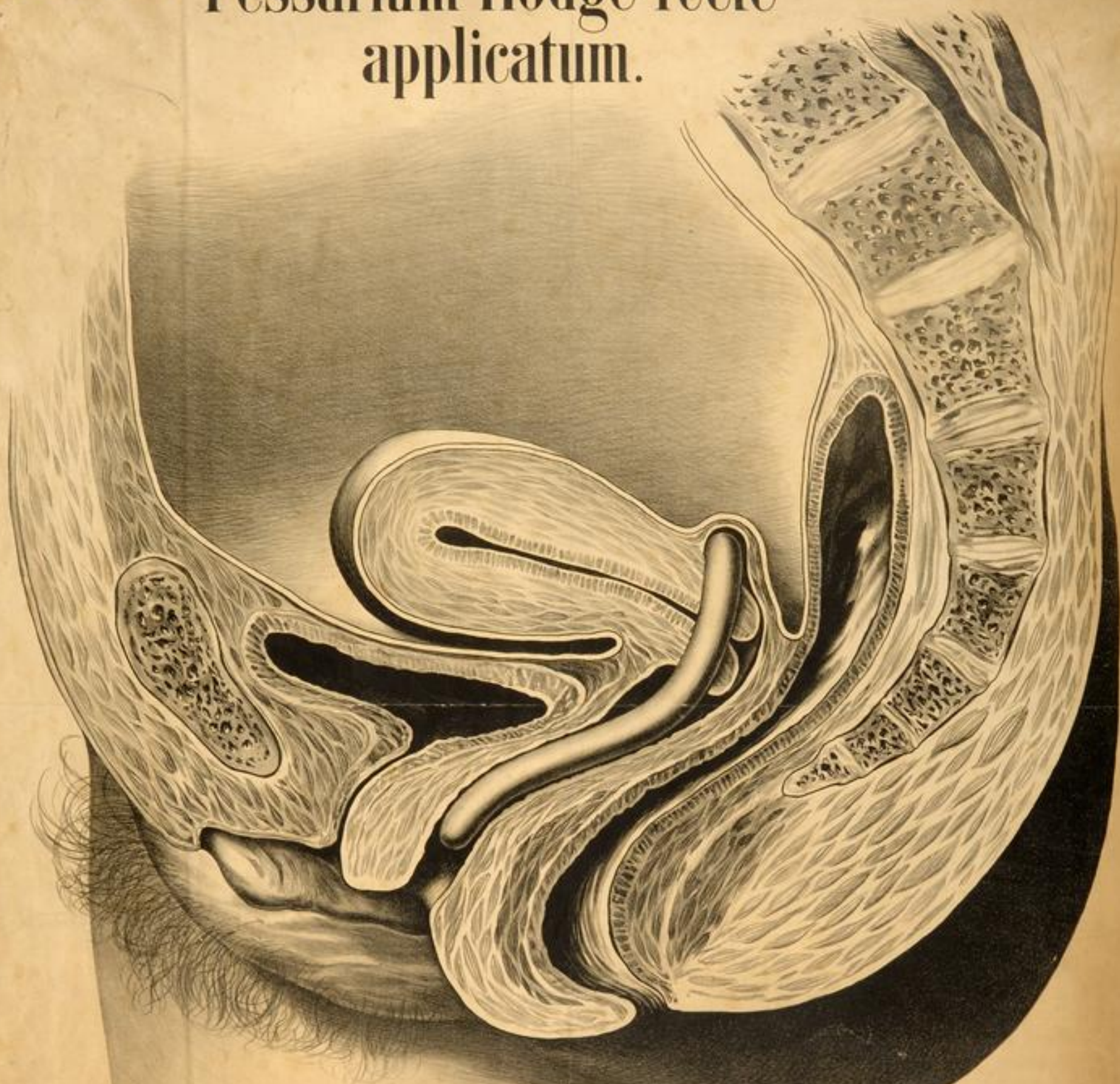

Prolapsus vaginae c.
elongatione cervicis.



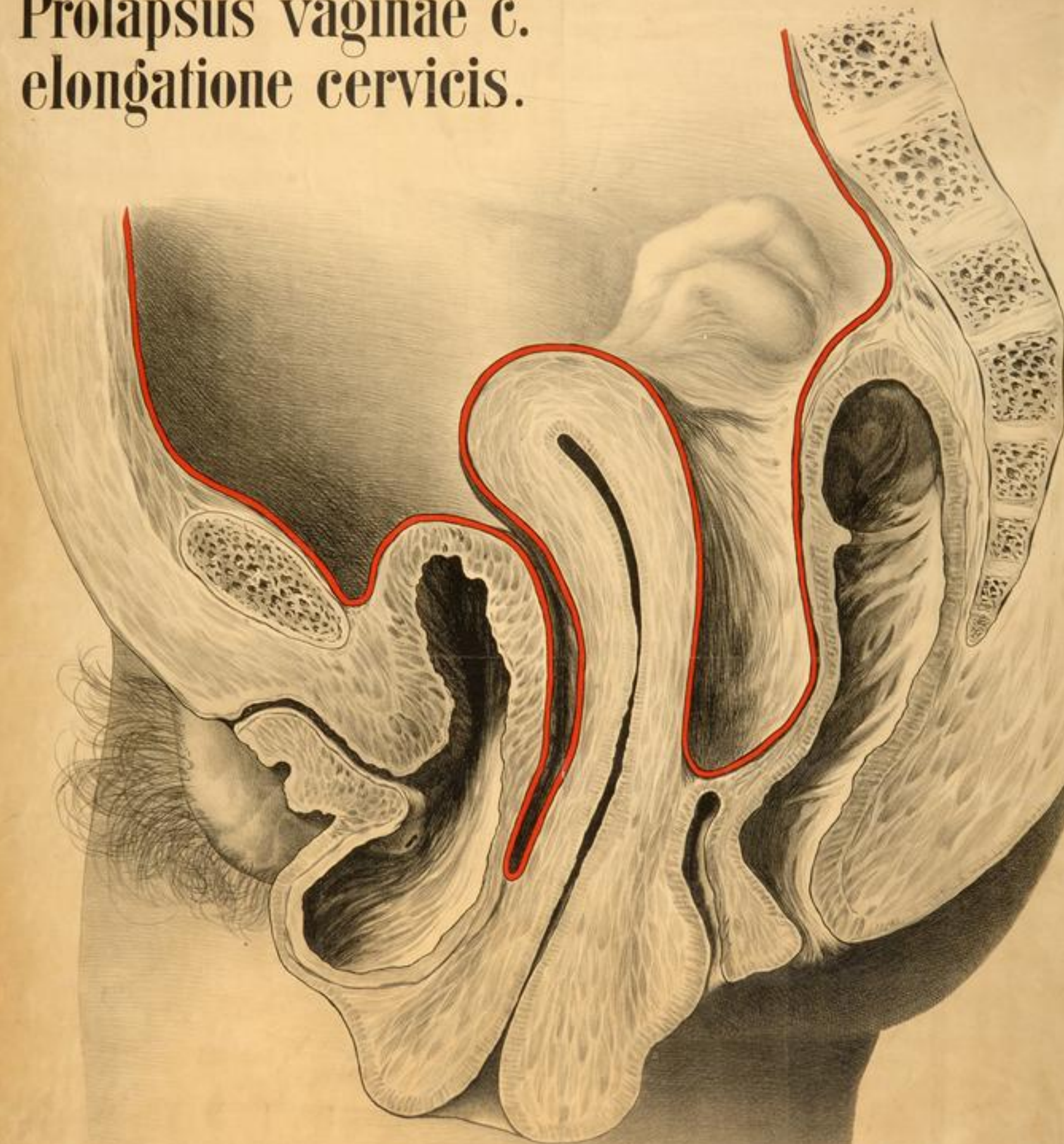

Tab. XIII.

Status cystoscopi in inspiciendo uretere dextro.

Hofmeister, Tabulae gynaecologicae

